

Case Report

Acute Tubular Injury in a Woman with Placental Abruption

Chien HP^{1,3}, Liu J² and Arend LJ^{3*}¹Department of Anatomic Pathology, Keelung Chang-Gung Memorial Hospital, Taiwan²Department of Nephrology, Howard County General Hospital, USA³Department of Pathology, Johns Hopkins University School of Medicine, USA

***Corresponding author:** Arend LJ, Department of Pathology, Johns Hopkins University School of Medicine, 720 Rutland Ave., Ross 632E, Baltimore, MD 21205, USA, Tel: 443-287-0166; Fax: 410-502-5862; Email: ljarend@jhu.edu

Received: September 16, 2014; **Accepted:** October 14, 2014; **Published:** October 17, 2014

Case Presentation

A 38-year-old G4P2 woman with no past medical history presented in labor at 38 weeks gestation. She had an uneventful course of pregnancy. There was no history of gestational diabetes, proteinuria, or hypertension. Initial serum creatinine was 1.1mg/dL. Fetal heart rate decelerations were noted and emergency C-section was performed. During the operation, placental abruption was noted. A living and healthy infant was delivered. However, the patient was noted to have several sites of uterine bleeding, which were sutured. Uterine fibroids were also noted. After abdominal closure, massive vaginal bleeding was noted and the patient's blood pressure dropped. Hysterectomy and left salpingo-oophorectomy was performed. Both ureters were examined prior to closure and found to be intact. Bloody urine was also observed during the operation. After surgery, there was acute renal failure, with creatinine rising from 2.5mg/dL on the first post-op day to 7.2mg/dL over three days. Under the impression of acute tubular necrosis or rapidly progressive glomerulonephritis, a renal biopsy was performed.

The renal biopsy revealed acute tubular injury with cytoplasmic vacuolization, apical blebbing, focal epithelial flattening, and large intraluminal collections of eosinophilic granular material. Occasional intracytoplasmic eosinophilic globules were present (Figure 1). The intraluminal material was strongly positive for myoglobin (Figure 2a). Ultrastructurally, the renal tubules showed intraluminal electron-dense material with peripheral lucent rims (Figure 2b). Enlarged mitochondria were also noted in the tubular epithelial cells (Figure 2c).

Discussion

Placental abruption refers to premature placental separation from the uterus prior to the delivery of the fetus. It can cause massive bleeding from the abruption site, disseminated intravascular coagulation, hypertonic uterine contracture, and both maternal and perinatal morbidity. While in most cases the etiology is unclear, placental abruption could be associated with abdominal trauma,

uterine anomaly, preeclampsia, and smoking. The patient had multiple uterine leiomyoma with the largest one more than 8cm in diameter. In one retrospective study, multiple and large (>5cm in diameter) uterine leiomyomata are associated with a higher risk of preterm premature rupture of membrane, but no correlation with placental abruption [1].

During the surgery, the patient had massive blood loss (total blood loss approximately four liters) and she developed acute kidney injury after the surgery. Kidney biopsy showed acute tubular injury with cytoplasmic vacuolization and regenerative nuclear changes of tubular cells, and abundant intratubular myoglobin casts. Changes were compatible with myoglobinuric acute tubular injury.

Myoglobinuria, i.e., increased myoglobin in the urine, results from rhabdomyolysis caused by skeletal muscle injury. Causes of rhabdomyolysis include a wide range of mechanical, pharmacologic, metabolic, infectious, and genetic factors [2]. Lampley *et al.* reported a pregnant woman who used cocaine and 18 hours thereafter presented

Abstract

Here we report the case of a young woman who developed acute renal failure following prolonged cesarean section delivery. The surgical procedure was complicated by placental abruption and uterine leiomyomata. A kidney biopsy for persistent renal failure revealed acute tubular injury from an unexpected source.

Keywords: Placental abruption; Rhabdomyolysis; Myoglobulinuria; Acute tubular injury

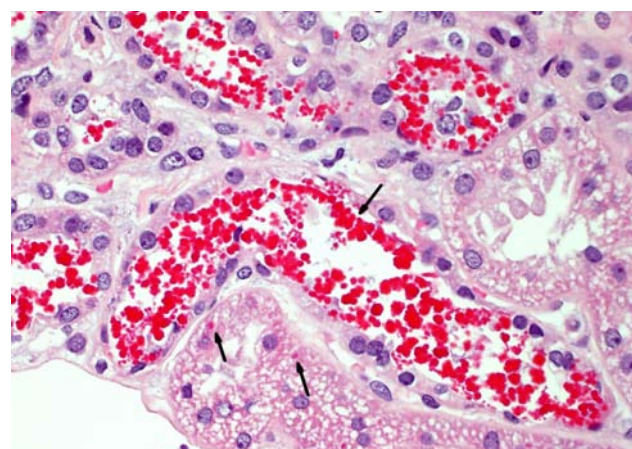

Figure 1: Black arrows indicate intraluminal eosinophilic granules and intracytoplasmic eosinophilic globules.



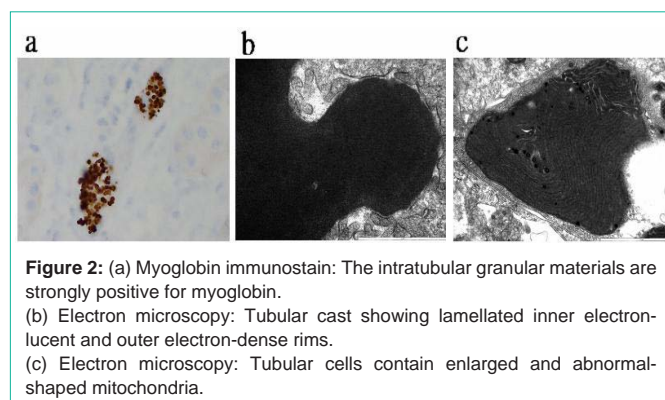

with placental abruption and rhabdomyolysis, both of which are complications of cocaine use [3]. There was no history of drug abuse in the current patient. The patient received prolonged laparotomy surgery. A prolonged surgery with persistent pressure on skeletal muscle is known to be a cause of postoperative rhabdomyolysis [4]. Other risk factors of postoperative rhabdomyolysis include morbid obesity, diabetes mellitus [5], and certain anesthetic medications, such as propofol [6] and succinylcholine [7]. In this patient, the combination of the length of the operation and hemodynamic change might have contributed to the development of myoglobinuric acute tubular injury.

Megamitochondria are a non-specific morphologic change and can be seen in a variety of conditions. The most common causes are ischemia and various types of acute tubular injury [8,9], which are relevant in this case. The megamitochondria observed in acute tubular injury tend to show expansion of mitochondrial matrix with broken cristae [9]. However, in our case, the enlarged mitochondria display normal electron density and well preserved cristae. Therefore, other possible causes of megamitochondria cannot be excluded,

including drugs and toxin exposure (eg, antiviral drugs, antiepileptic drugs), diabetes, Wilson's disease and mitochondriopathies.

After renal biopsy, the patient's serum creatinine continued to rise, up to 8.9 mg/dL and she was oliguric despite hydration for the suspicion of acute kidney injury from hemodynamic change. After hemodialysis for 2 weeks, the patient was discharged with a stable creatinine at 4.0 mg/dL. One month later, her kidney function improved and serum creatinine was 1.2 mg/dL.

References

1. Ciavattini A, Clemente N, Delli Carpini G, Di Giuseppe J, Giannubilo SR, Tranquilli AL. Number and size of uterine fibroids and obstetric outcomes. *J Matern Fetal Neonatal Med*. 2014.
2. Slater MS, Mullins RJ. Rhabdomyolysis and myoglobinuric renal failure in trauma and surgical patients: a review. *J Am Coll Surg*. 1998; 186: 693-716.
3. Lampley EC, Williams S, Myers SA. Cocaine-associated rhabdomyolysis causing renal failure in pregnancy. *Obstet Gynecol*. 1996; 87: 804-806.
4. Targa L, Droghetti L, Caggese G, Zatelli R, Roccella P. Rhabdomyolysis and operating position. *Anaesthesia*. 1991; 46: 141-143.
5. Lagandré S, Arnalsteen L, Vallet B, Robin E, Jany T, Onraed B. Predictive factors for rhabdomyolysis after bariatric surgery. *Obes Surg*. 2006; 16: 1365-1370.
6. Fudickar A, Bein B. Propofol infusion syndrome: update of clinical manifestation and pathophysiology. *Minerva Anesthesiol*. 2009; 75: 339-344.
7. Pedrozzi NE, Ramelli GP, Tomasetti R, Nobile-Buetti L, Bianchetti MG. Rhabdomyolysis and anesthesia: a report of two cases and review of the literature. *Pediatr Neurol*. 1996; 15: 254-257.
8. Wakabayashi T. Megamitochondria formation - physiology and pathology. *J Cell Mol Med*. 2002; 6: 497-538.
9. Herlitz LC, Mohan S, Stokes MB, Radhakrishnan J, D'Agati VD, Markowitz GS. Tenofovir nephrotoxicity: acute tubular necrosis with distinctive clinical, pathological, and mitochondrial abnormalities. *Kidney Int*. 2010; 78: 1171-1177.